FINAL for DOE, JANE (S2010-099999)

ODL
OncoDiagnostic Laboratory, Inc.
"A Partnership in Excellence"

C. H. Park, M.D., Lab Director
C.F. Galang, M.D., Co-Director
Y. S. Park, M.D., Pathologist
H. Xu, M.D., Ph.D., Pathologist
K. L. Cooper, M.D., Pathologist
G. Sharma, M.D., Pathologist

812 Huron Road Suite 520, Cleveland, Ohio 44115 Office: 216-861-5846 Fax: 216-861-1720 Toll Free: 800-527-6446 www.OncoDiagnostic.com

Account Name & Address
ODL*ODL
DR. JOSEPH SMITH
812 HURON ROAD, SUITE 520
CLEVELAND, OH 44115
Phone: 216-861-5846 **Fax:** 2168611720

Cc: **Cc:** **Cc:**

Patient Name: DOE, JANE
Case Number: S2010-099999
Date of Birth: 05 14 1955
Age: 55
Collection Date: 07 18 2010
Received Date: 07 21 2010

CLINICAL INFORMATION
Pre-op Dx: History of polyps; Post-op Dx: Diverticulosis, polyps

IMAGE

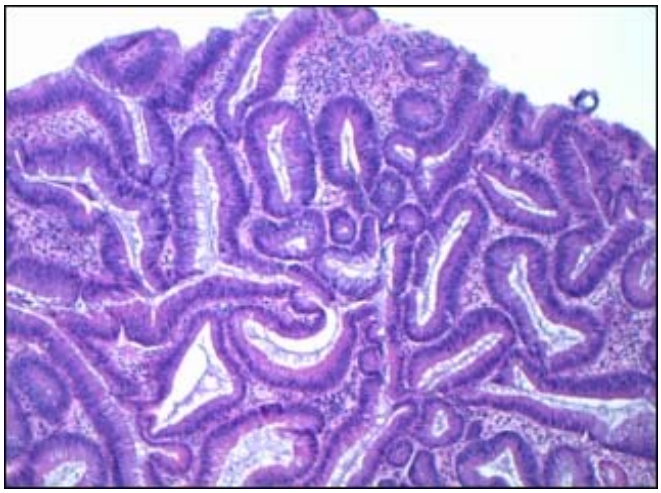
Tubular adenoma

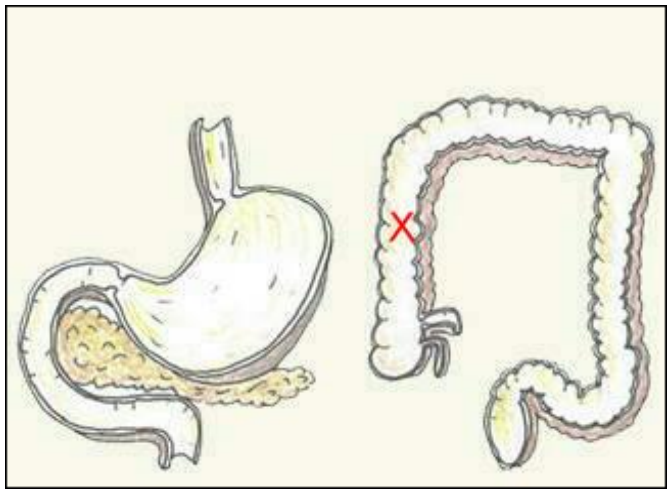

Biopsy site

DIAGNOSIS
RIGHT COLON, POLYPECTOMY:
- TUBULAR ADENOMA, MULTIPLE FRAGMENTS.

Gross
Received in Oncofix II are multiple fragments of white-tan soft tissue measuring 0.4 x 0.6 x 0.9 cm in aggregate. The specimen is submitted in toto in 1 cassette.

MICROSCOPIC DESCRIPTION
One H&E stained slide is examined.

CHANHO H. PARK, M.D.
(Case signed 07 22 2010)